

Stage Two

Overarching case scenario 42

AGE AND GENDER 60 years, Male

ETHNIC BACKGROUND Caucasian

OCCUPATION AND HOBBIES Managing Director Hobbies: Pilots Licence (own private plane); golf

PRESENTING SYMPTOMS AND HISTORY: Routine eye examination (2 yr), No headaches or visual problems. Wearing spectacles for both distance & reading: finds them OK for everything except playing golf. Previous history of blunt trauma to the left eye when 15 years of age, seen at Moorfields Eye Hospital and diagnosed as having recessed anterior chamber angle in this eye.

GENERAL HEALTH AND MEDICATION Takes atenolol for blood pressure.

PRESENT Rx, CENTRATION AND ACUITIES

R +1.50 / -0.50 x 50 6/6 Add +2.00 N5 L +1.75 / -0.75 x 130 6/6 Add +2.00 N5 66/62mm

PD/NCD 66/62 mm

VISION R 6/18 L 6/18

PINHOLE VISION R 6/6 L 6/6

REFRACTION R +1.75 / -0.75 x 45 6/5 Add +2.00 N5 L +2.00 / -1.00 x 130 6/5 Add +2.00 N5

VA Distance R 6/5 L 6/5 Binoc. 6/5

Near R N5 L N5 Binoc. N5

ACCOMMODATION R 2.50 D L 2.50 Binoc. 2.50

BINOCULAR STATUS D NMD N 4Δ XOP NMV

MOTILITY Full with no discomfort

CONVERGENCE 8cm

PUPIL REACTIONS D,N,C all full R&L, No RAPD

FUNDUS EXAMINATION See attached

FIELDS See attached

IOP R 15 mmHg L 20 mmHg @ 11.00am Perkins

EXTERNAL EYE EXAMINATION See attached

Fundus RE

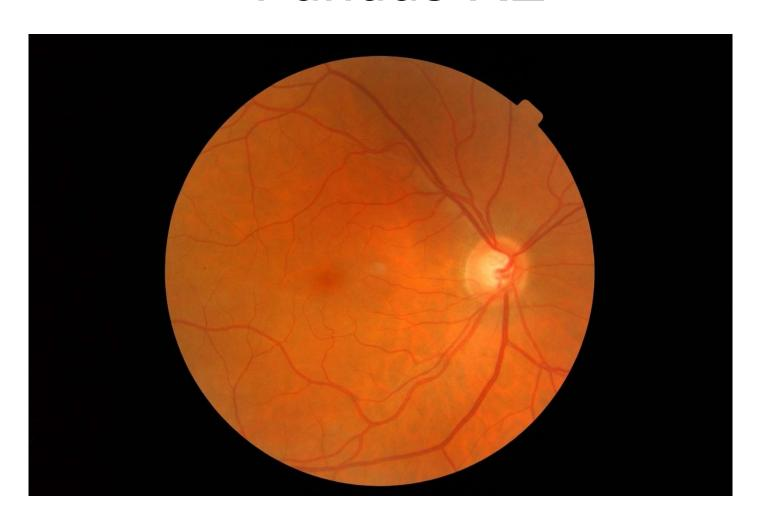

Fundus LE

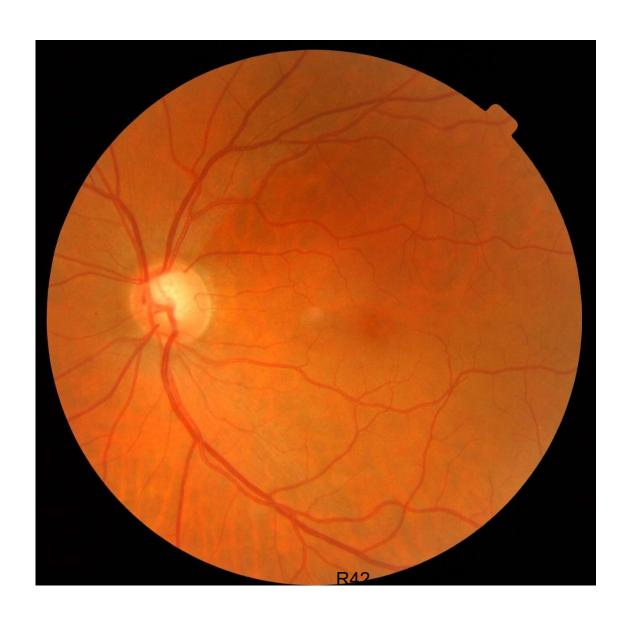

External Eye RE

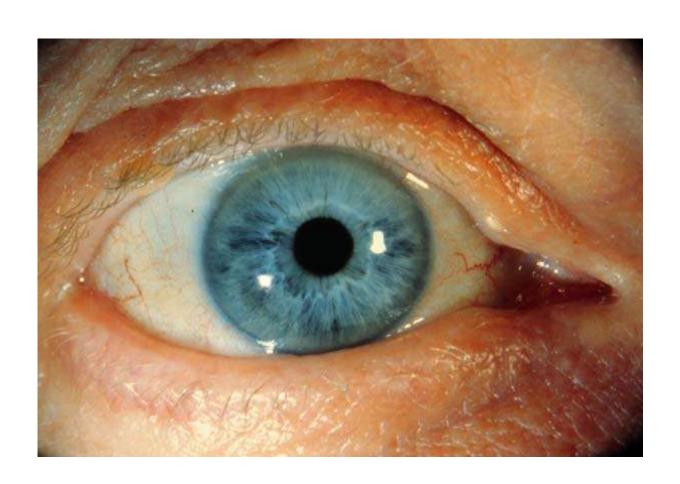

External Eye LE

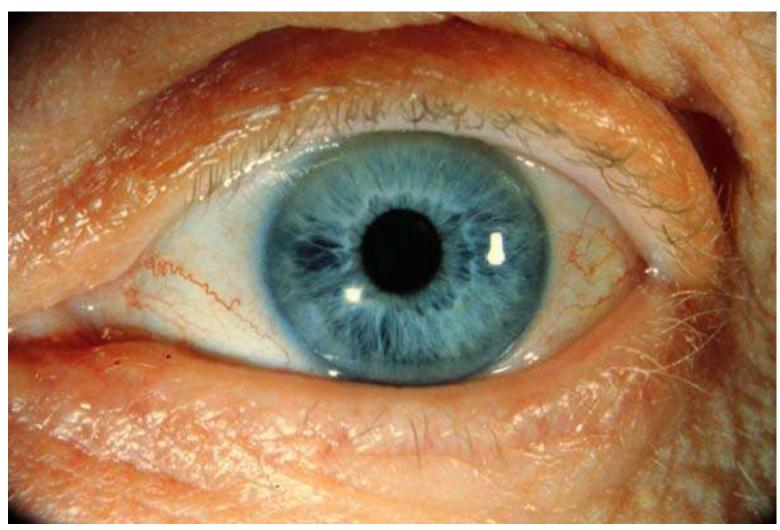

Field RE

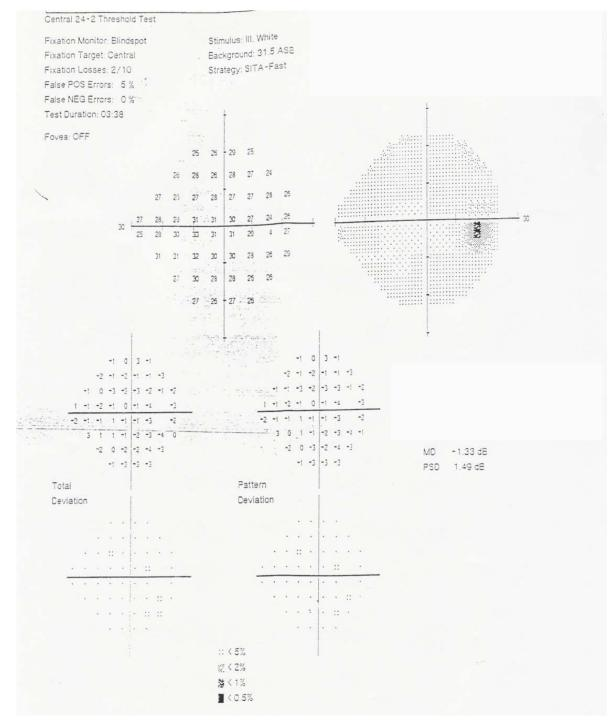

Field LE

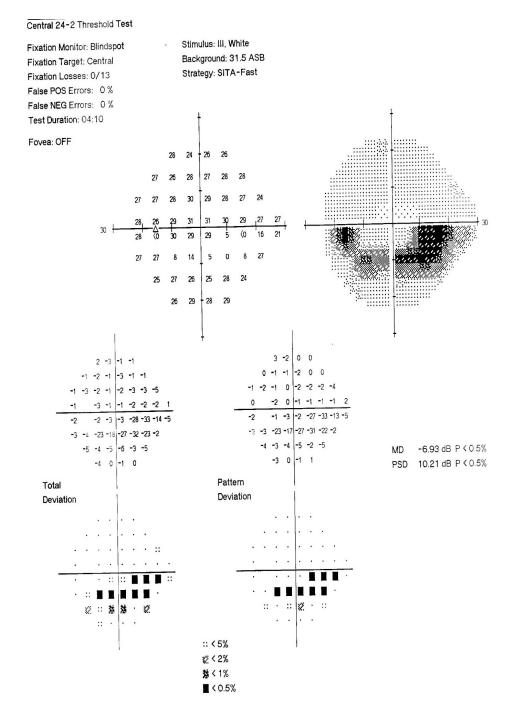

Colour Vision Binocular

			¬					
PLATE	SCORE	NORMAL	DEFICIENT	MEYK GB	ANOPIA PROT ANOMALY		ANOPIA	
1	12_	- 12	12	12	12	12	12	12
2	8	8	3	-				
3	6	6	. 5	-				
4	29	29	70	-				
5	57	57	35	-				
G	S	5	2	-	,			
. 7	3	3	5	-				
8	15	15	17 ,	-	7			
9	74	74	21	-				
10	2_	2	-/X					
11	6	6	-/X					
12	97	97	-/X					
13	45	45	-/X					
14	5	5	-/X					
15	7	7	-/X					
16	18	16	-/X				-	
17	73	73	-/X					
18		-	5	-				
19		-	2	-				
20	_	-	45					
21		-	73	-				
22	26	26			6	(2)6	2	2(6)
23	42	12			2 .	(4)2	4	4(2)
24	35	35			5	(3)5	3	3(5)
25	96	96			6	(9)6	9	9(6)